## Images in Pneumonology

## Images in clinical Medicine -Anatomical Variation - Rib bridging

Evgenia Papathanasiou, Andriana I. Papaioannou, Stelios Loukides, Spyridon Papiris

2<sup>nd</sup> Respiratory Medicine Department, University of Athens Medical School, Athens, Greece A 32 year-old female patient, with no history of trauma or surgery, presented with an anatomical variation of the rib cage on the chest x-ray. An osseous bridge between the 1st and the 2nd rib on the right side was present. This was also confirmed by computed tomography (Figure 1 and Figure 2A-C).

This is an anatomical variation most common between the 1st and 2nd

ribs, and is typically unilateral. It may be present in one or more pair of ribs. It is known as Srb's anomaly. The bridges may be complete, or pseudarthrosis may be present. In a Korean study 5.000 chest x-rays of healthy adults were studied. Rib bridging was the fourth most common anatomical variation and most involved first and second ribs (42.9%).

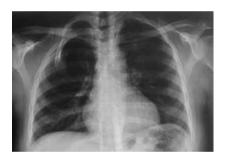

FIGURE 1

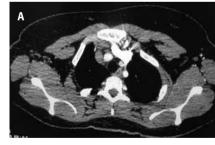

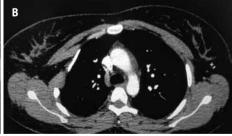

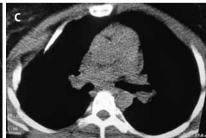

FIGURE 2. A, B, C.

## ΒΙΒΛΙΟΓΡΑΦΙΑ

- 1. Guttentag AR, Salwen JK. Keep your eyes on the ribs: the spectrum of normal variants and diseases that involve the ribs. Radiographics 1999;19:1125-42.
- 2. Skalski M. Srbs anomaly. Retrieved from https://radiopaedia.org/cases/srbs-anomaly
- 3. Ji Seon Joo, In Young Bae, Sung Tae Kim, Seung Min Kwak, Chul Ho Cho, Seung Wook Cho, et al. Shape and Incidence of Rib Variations in Chest Radiographs Tuberc Respir Dis 2000;48:45-53. Korean. Published online March 11, 2016.

## Correspondence

Dr. Andriana I Papaioannou 2<sup>nd</sup> Respiratory Medicine Department Chaidari, Greece Tel.: +302105831163, e-mail: papaioannouandriana@gmail.gr